

MONTHLY

# IMAGE

VON RECKLINGHAUSEN DISEASE



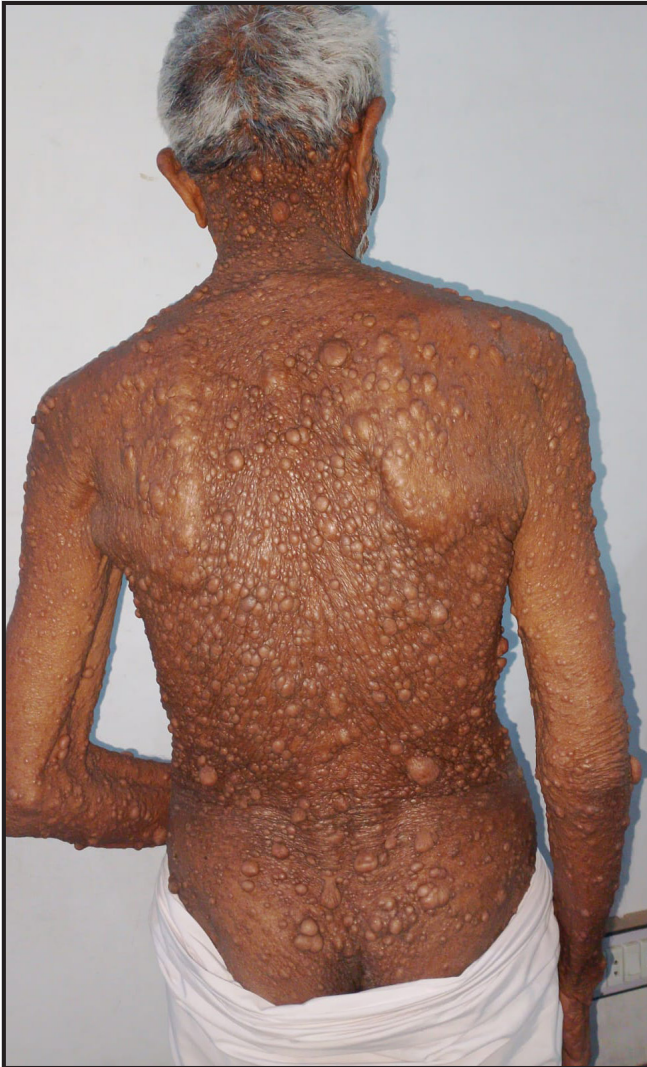

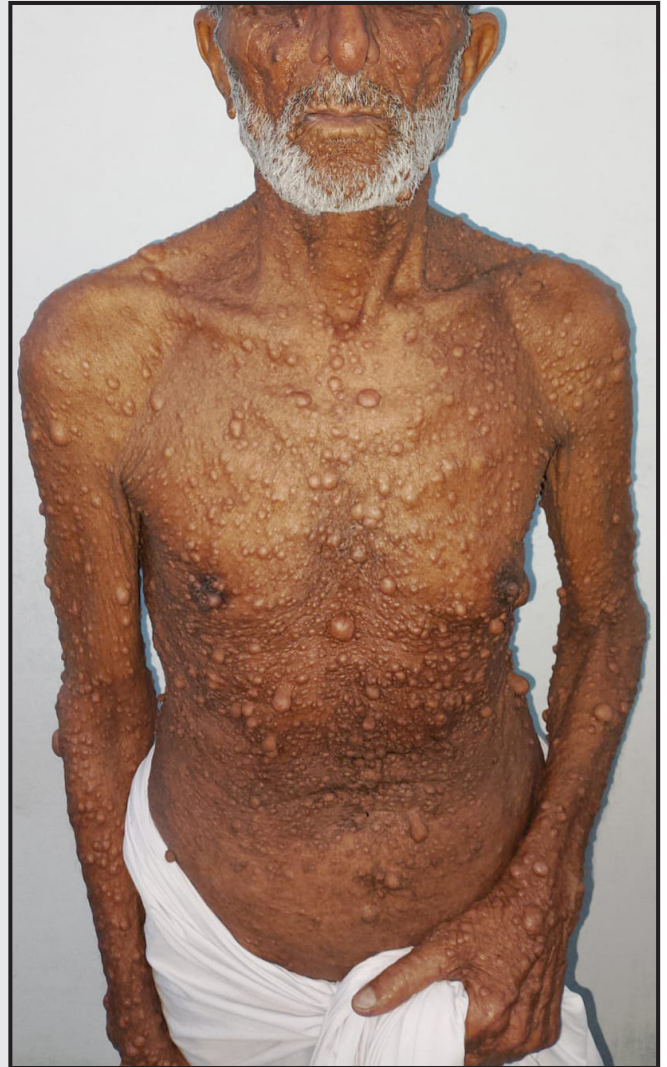

A 68 year old male presented with multiple discolored brownish skin lesion which are called neurofibromas. He had no other abnormalities of this disease.

Courtesy:

**Prof. Awais Shuja** FRCS, FCPS, MCPS-HPE  
Department of Surgery  
Independent Medical College, Faisalabad.

Kindly send interesting medical images  
with brief clinical summary at:  
[editor@theprofesional.com](mailto:editor@theprofesional.com)