

MONTHLY

# IMAGE

RIGHT BREAST GIANT FIBROADENOMA



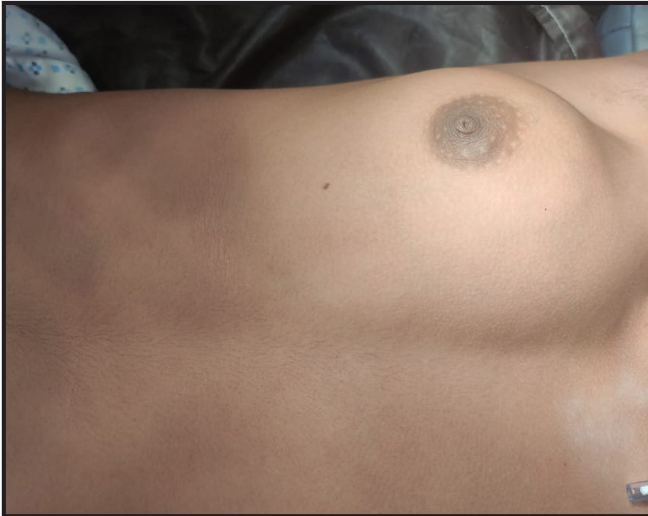

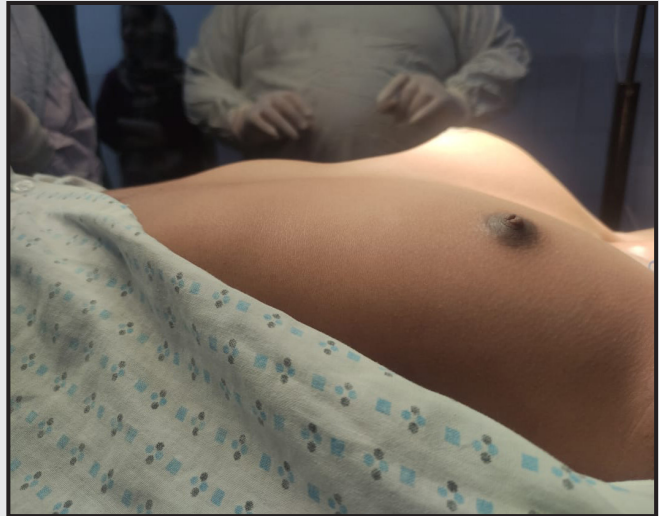

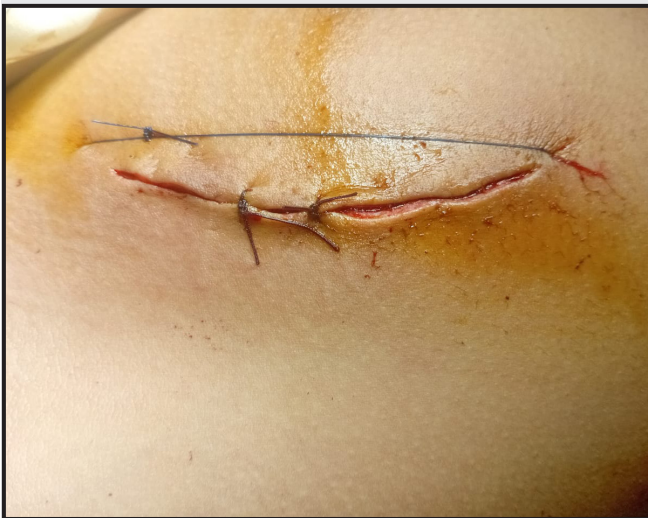

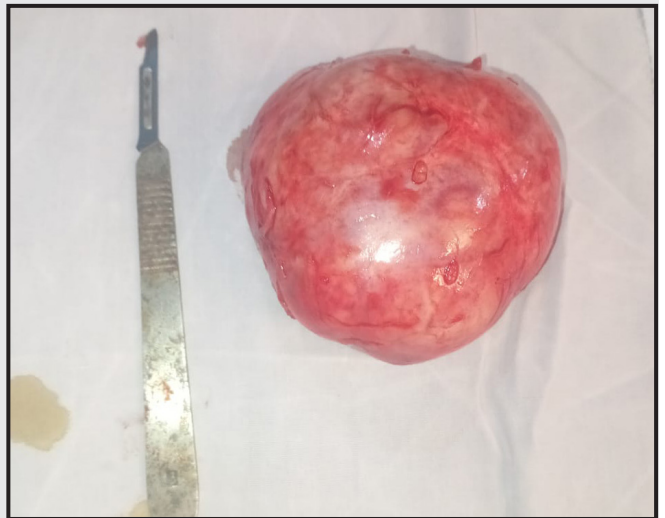

A 11 year old girl presented with lump in the right breast. On ultrasound it was solid well defined hypoechoic lesion. She underwent excision biopsy and it came back as benign fibroadenoma of breast.

The post-operative recovery was uneventful.

Courtesy:

**Prof. Awais Shuja** FRCS, FCPS, MCPS-HPE  
Department of Surgery  
Independent Medical College, Faisalabad.

Kindly send interesting medical images  
with brief clinical summary at:  
[editor@theprofesional.com](mailto:editor@theprofesional.com)