

DOI: 10.29309/TPMJ/2020.27.04.3893

- MBBS, DCP, M.Phil (Morbid Anatomy & Histopathology)
 Associate Professor Pathology Multan Medical & Dental College, Multan.
- MBBS
 Senior Demonstrator Pathology
 Central Park Medical College,
 Lahore
 - Consultant Pathologist
 Morristown, Overlook and Newton
 Medical Centers
 Atlantic Consolidated Laboratory
 100 The American Road, Morris
 Plains, NJ 07950.

Correspondence Address:

Dr. Afra Samad House No.68. Street No. 2. Mehrban Colony, Near MDA Chowk, Multan. afrasamad@yahoo.com

Article received on: 13/07/2019 Accepted for publication: 19/07/2019

RARE CASE OF COMBINATION OF WARTHIN TUMOUR WITH TUBERCULOSIS IN PAROTID GLAND.

Afra Samad¹, Namra Mahmood², Arbaz Samad³

ABSTRACT... We are reporting a case of tuberculosis within warthin tumour of left parotid area in a 72 years old male with findings of benign tumour with acute and chronic inflammation on FNA (Fine Needle Aspiration). Warthin tumour is a benign tumours of the salivary gland particularly parotid region. It is the second most common benign tumour. In addition the tuberculosis in a parotid gland is very rare. Further having tuberculosis within warthin tumour is quite rare. To best of our knowledge there is the only few cases which are being reported.

Key words: Parotid Gland, Tuberculosis (T.B), Warthin Tumour (WT).

Article Citation: Samad A, Mahmood N, Samad A. Rare case of combination of warthin tumour with tuberculosis in parotid gland. Professional Med J 2020; 27(4):870-872. DOI: 10.29309/TPMJ/2020.27.04.3893

INTRODUCTION

Warthin tumour is the second most benign tumour of parotid region. The other name of it is papillary cystadenoma lymphomatosum. It usually presents in 5th & 6th decade as round oval masses in the salivary gland. Most of the patients are smokers.² Microscopically it is composed of double layer of epithelial cells resting on dense lymphoid stroma with multiple germinal centers. Because of lymphoid tissue lymph node related pathology like lymphoma T.B and metastatic tumour can be develop.³ To best of our knowledge only few cases are reported in literature with T.B with warthin tumour of parotid.⁴

Case Presentation

We are reporting a case of 72 years old smoker male having left parotid swelling for last 30 years with recent skin ulceration with pussy and blood discharge. On fine needle aspiration (FNA) the features are suggestive of benign tumour with acute and chronic inflammation (Figure-1). Open biopsy of left parotid lesion was done. Gross examination showed two pieces of gray white tissue each measuring 0.7x0.6x0.5cm and 1.0x0.8x0.7cm.

On microscopic examination there was glandular structures lined by large oncocytic cells. These glands contained secretions. Lymphoid cells are seen between the glands but only single follicle without germinal center is noted. Also seen were multiple granulomata composed of lymphocytes, neutrophils, epithelioid cells and good number of multinucleated giant cells. The histological features are suggestive of tuberculosis within warthin tumour (Figure-2).

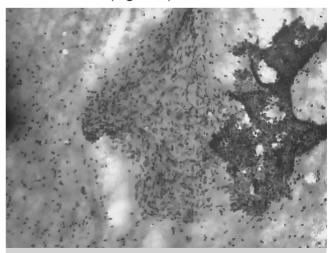

Figure-1. SMEARS of FNA show cluster of epithelial cells along with chronic inflammatory cells (100x)

Both tissues are passed entirely in two blocks.

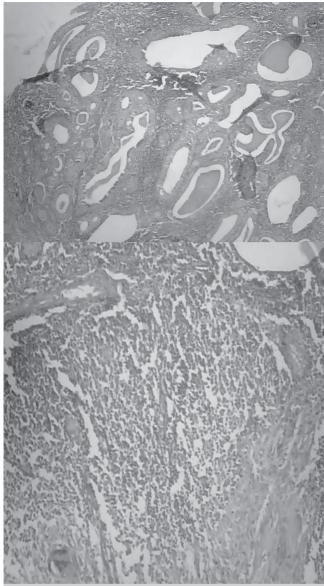

Figure-2. Microscpic appearance of warthin's tumour along with tuberculous granuloma on biopsy slides (100X)

DISCUSSION

This is a case of rare presentation of tuberculosis with in the warthin tumour of parotid gland. There are multiple lesion which can occur in parotid like sialothiaisis, sialadenitis and tumours both benign and malignant. WT is the second most common benign tumour of salivary gland. The diagnosis of T.B is difficult as it mimics with inflammatory

conditions. Also it is very rare to have T.B in the parotid gland, only about 2.5-10% of all parotid lesions.⁶

Overall morbidity due to extra pulmonary T.B is only about 25%. Diagnosis of T.B in parotid gland on FNA cytology is quite difficult to diagnosis and to differentiate it from tumour. Most cases are diagnosed on histopathology of biopsy.

CONCLUSION

This case report points out the although T.B is rare in parotid area along with tumour especially warthin Tumour but it still exists.

Conflicts of Interest

No potential conflict of interest relevant to this article was reported.

Copyright© 19 July, 2019.

REFERENCES

- Lin CH, Chen MK. Mycobacterium tuberculosis infection within a parotid Warthin tumor: Magnetic resonance imaging appearance. International Journal of Case Reports and Images 2013; 4(7):363–367.
- 2. Handra-Luca A. Salivary glands Epithelial / myoepithelial tumors Warthin tumor. PathologyOutlines.com, Inc; 2003-2018.
- Lee H,Suh S. Tuberculosis infection within a Warthin's tumor of the parotid gland: A case report. J Korean Soc Radiol 2011; 65(3):213-216.
- Ozcan C, Apa DD, Aslan G, Gülhan S, Görür K. Mycobacterium tuberculosis infection within parotid gland Warthin tumor. J Craniofac Surg 2008; 19:1561-1565.
- Garg R, Verma SK, Mehra S, Srivastawa AN. Parotid tuberculosis. Lung India 2010 Oct; 27(4):253–5.
- 6. Chou YH, Tiu CM, Liu CY, Hong TM, Lin CZ, C HJ et al. **Tuberculosis of the parotid gland sonographic manifestations and sonographically guided aspiration.** J Ultrasound Med 2004; 23:1275–1281.
- 7. Archontaki M, Stamou AK, Hajiioannou JK, Kalomenopoulou M, Kyrmizakis DE. Intraparotid lymph node tuberculosis. B-ENT 2008; 4(1):35–7.

AUTHORSHIP AND CONTRIBUTION DECLARATION			
Sr. #	Author(s) Full Name	Contribution to the paper	Author(s) Signature
1	Afra Samad	1st Author	Apra Samad.
2	Namra Mahmood	2nd Author	name.
3	Arbaz Samad	3rd Author	Drbozs