The Professional Medical Journal www.theprofesional.com

DOI: 10.17957/TPMJ/17.4099

1. FCPS Medicine FCPS Nephrology Assistant Professor Department of Medicine Bolan Medical College Bolan Medical Complex Hospital, Quetta. Doctor's Hospital, Patel Road Quetta.

2. FCPS (Gen. Medicine) Professor & Head of Medicine Department Bolan Medical Complex Hospital, Quetta.

3. MBBS House Officer Bolan Medical Complex Hospital, Quetta.

Correspondence Address:

Dr. Irfana Hassan FCPS Medicine FCPS Nephrology Assistant Professor Department of Medicine Bolan Medical College Bolan Medical Complex Hospital Quetta. Doctor's Hospital Patel Road Quetta. dr irfana hassan@yahoo.com

Article received on: 02/06/2017 Accepted for publication: 29/09/2017 Received after proof reading: 06/10/2017

INTRODUCTION

Urine analysis was the first laboratory test performed in medicine and has been used for several thousand years. Today it continues to be a powerful tool in obtaining crucial information fordiagnostic purposes in medicine.¹

In the 17th and the 18thcentury several authors performed urine microscopy, but in the 19th century, however the urine microscopy began to be used systematically and further advanced continued.²

Light microscopy was done initially for urine analysis. Later on with the discovery of phase contrast microscopy it was foundto be useful in urine analysis. Phase contrast microscopy is an optical microscopy technique that converts, phase shifts in the light passing through a transparent specimen to brightness changes in the image phase shifts themselves are invisible but become visible when shown as brightness

HAEMATURIA;

PHASE CONTRAST MIĆROSCOPIC EXAMINATION OF 100 CASES FOR LOCALIZATION OF SOURCE OF BLEEDING

Irfana Hassan¹, Abdul Baqi Durrani², Alishba Karim³

ABSTRACT... Introduction: Urine analysis was the first laboratory test performed in medicine and has been used for several thousand years. Today it continues to be a powerful tool in obtaining crucial information for diagnostic purposes in medicine.¹ Aims and Objectives: To estimate the source of bleeding by erythrocyte morphology on PCM, in patients with haematuria. Study Design: Descriptive. Setting: The Nephrology and Urology out Patients. Period: 2014 to 2015. Methods: Urinary samples were collected from 100 random patients who presented with haematuria. Samples were examined by face contrast microscope.Urine RBCs were identified as isomorphic and dysmorphic, proportion was taken, >20% of either cells were used for localizing the source of bleeding. Later on, finding was furtherconfirmed by ultra sound or other investigations like renal Biopsies and cell cytology. Result: In our study we found that not only the correct bleeding site can be located with a high specificity, but also additional findings can be looked for with a little background knowledge of patient's medical history. Conclusion: Phase contrast microscopy should be used by the clinicians for gathering the primitive information in the patients with haematuria.

Key words: Phase contrast microscopy, Urine DR, Hematuria
Article Citation: Hassan I, Durrani AB, Karim A. Haematuria; phase contrast microscopic examination of 100 cases for localization of source of bleeding. Professional Med J 2017;24(10):1589-1592. DOI:10.17957/TPMJ/17.4099

variations. PCM was invented in 1930 by Nobel prize winner Fritz Zernike.

METHODS

Fresh midstream urine samples (15-30ml) were obtained from patients attending the nephrology, urology and medicine clinics.

Patients particular were filled in a Performa already designed for this study. Provisional diagnosis was written on Performa and specific numberswere allotted to patient and the urine sample.

Following the standards of urine microscopic examination.

The microscopic appearance of the urine sample was recorded including clarity, colour and any visible haematuria.

Multisticktest papers were used for detecting presence of proteins (albumin) and haemoglobin,

PH and specific gravity were recorded.

For light microscopy urine samples were centrifuged and supernatantfluid was decanted sediment was fixed and slide was checked.

As a final step urine was prepared for PCM as follows. For those samples with gross haematuria, a slide was prepared from one drop, without making the sediment.

In case of microscopic haematuria (suspected cases) the sediment was prepared as for the plain microscopy and slide was prepared. Slides were screened by PCM at low magnification (x128) for RBCs and once found with oil immersion lance was used. Haematuria was considered to be present when one RBC per two high power fields was found.

The morphology was classified mainly as dysmorphic or isomorphic but other rare forms were also documented. Final diagnosis was further confirmed by ultrasound, renal biopsies, cytology, cystoscopy and other investigations as required.

RESULTS

100 patients were included in the study; from them 100 midstream urine samples were collected all samples were examined by PCM. Age of the patients ranged from 13-84 years with a mean age of 55 years.

58 (84%) 100 patients were females (consisting of 4 sisters from a sickle cell family and one post renal transplant patient. 42 (16%) were males. Overall 6 patients were between the age of 13 - 18 year.

The final diagnosis established in this group of patients was following. 20 patients were diagnosed with calculus disease, 4 with bladder growth, 3 patients from fame family were diagnosed having polycystic kidney disease. 37 patients were having glomerulonephritis. (FSGS (13), lupus nephritis (20), IgA nephropathy (2) membranous GN (2)). FSGS patients consisted of a family of four sisters among others.

2

3 patients with snake bite, 1 post-transplant patient, 3 sickle cell patients from the same family. 28 patients with UTI were further divided as 22 with DM, and 8 without DM. UTI patients were further divided as having fungal or bacterial or both organism were seen on C/S of urine samples of these patients. Out of 58 females 18 of reproductive age were also having severe IDA HB < 6.7 gm per/DL. They had an interesting finding of elliptocytes as described in another study conducted in 2011.

Out of 100 patients 17 (14.11%) were having gross hematuria the rest 83 (85.89%) were diagnosed having hematuria on dipstick light microscopy and PCM.

But initially multistix test was performed on all the patients and no false negative results were detected by mulistix test. Proteinuria was indicated in a concentration of 0.3 g/l in 68 (85.29%) of the urine samples (42+22+4) 42 were confirmed cases of GNs of 83 patients having confirmed hematuria on PCM (14.71%) the distribution of RBCs was done as dysmorphic or isomorphic on the bases of morphology of cells.

Discussing the details of shapes of cells out of these 100 cases of hematuria, 37 were having glomerulonephritis as were conformed later on by renal biopsy.

	Dysmorphic RBCs	Isomorphic RBCs
GN	>80 %	<20 %
Stone deceases	<20%	>80%
UTi	<10%	>90%
Growth	<30%	>70%
Snare bite	50%	50%
Sickle cells	>60 %	<40%

DISCUSSION

This study showed that glomerular and nonglomerular bleeding can be differentiated with a high level of accuracy by PCM of urine sample patients with haematuria patients. Not only this but PCM can also detect some a typical cell which can be clue to some important early diagnosis as decoy cells in post renal transplant patients.³

The result of this study were compared with other studies done on the same topic.

Phase couthers microscopy is without staining is a simple test to screen the urine of the recipient of barhais emphasized. Any kidney unit should have the facility of detecting the decoy cell on PCM in spot urine. The usefulness of phase contrast microscope in urine examination has been emphasized by many studies in past.⁴

Our results of erythrocytes shape based findings are almost the same as found in all the studies done in the past. In this study we tried to find some other shapes of urinary erythrocytes which can be related to other systemic diseases other than renal pathologies as. Since the publication of fairly and birch⁵ two main types of urinary erythrocytes were brought to the world of nephology.⁶

Isomorphic RBCs mostly appear as round or biconcavecells with smooth surface (Figure-1).

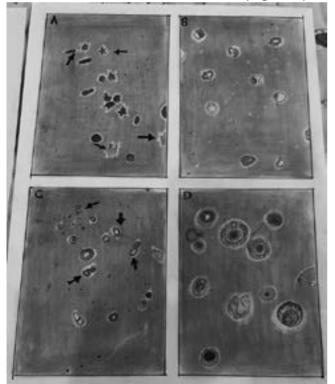

Dysmorphic RBCs have irregular shape and contour (Figure-2) and a wide morphological spectrum which also includes the cells called acanthocytes.^{7,4}

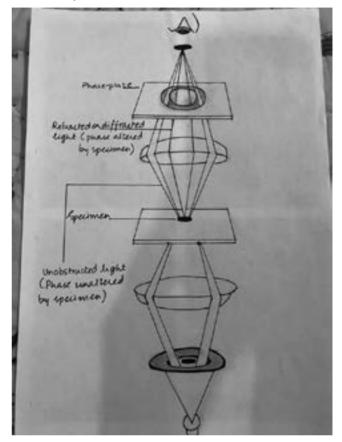

In vast majority of patient's RBC morphology can be categorized as isomorphic or dysmorphicoccasionallyhowever other types of RBCs can be found in urine. Based on data available in the literature, these can be categorized as sickle cell, poikilocytes, anisocytes, elliptosytes and daccrocytes.⁸

In over study we could find sickle cell in a sickle cell family on urine microscopydone by PCM as is mentioned in other studies.^{9,10,11,12,13}

We could also locate anisocytes and elliptosytes in patients (female with severe iron deficiency anaemia)(HB< 8.0 gmldL) as is mentioned in other studies¹⁴) about G1 cells which are basically the acanthocytes were seen frequently among dysmorphic cells.¹⁵

G1 cells are doughnut shaped cell with one

or more blebs useful new classification of dysmorphic cells.

In our study cases of were included and idenficiation¹⁶ pomt of care diagnostic test for chil rood urinary tract infection phase contrast microscopy for bacteria stick testing and countering whited blood cells

At vains with the common and indespread view aA/ MUC can also be identified with contioned were methods even thougculuriecytol still rephasente gold standard over study also included 4 TTC patients with applical cell on patients with alypical cello or PCM which were provere have on by give invesrigations.17

Copyright© 29 Sep, 2017.

REFERENCES

- 1. Eihtevery G, Hoatin GL, Rial RJ. Introduction to urinalysis: historical perspective and clinical application. Methods MPOL ioL. 2010: 1-12.
- Fogazzi GB, cameronts, Ritze, ponticell C. The history 2. of uevie microscopy to the end of 19th century. AMJ Nephies 1994: 14(4-6):452-7.
- Gai M. Larfranco G. Segolori GP. Décor cell in urine 3. transplant proc. Dec 2005; 37(10):4309-10.
- 4. Muhammad KS, BdeshaAS, Sheel ME, RON, Coleman DV. Hematuria: An algorithmic approach to finding the cause. Cleveland clinic journal of MED. Nov 2002; 69(11):870-884.
- 5. Brich DF, Fairelly KF. Hamaturiaglomreula or monglomeraluar lancet 1979; ii 845-6.
- Rohts R. Rathert Microspihcdysmorphic advances in 6. identification of glomerulaedysmorphic erythrocytes

I wost 1991; 146:680-4.

- 7. Koler H, wandelE, Brunck B. Acanthocytaria a chaeactiericmankew of glomeaular bleeding kidney int 1991; 40:115-120.
- 8. Nephronclinpract 2012; 120:c36 -c41.
- 9. Rath B, Turner C, Hartly B. What makes red cell dysmorphic in glomerular haematuria? PediatrNephrol 1992; 6:424-427.
- 10. Fogazzi GB, Leong So, Cameron JS. Don't forget sickled cells in the urine when investigating a patient for haematuria. Nephrol dial transplant 1996: 11:723-725.
- 11. Goodwin WE, Alston EF, Semans JH. Hematuria and sickle cell disease: unexplained gross unilateral, renal haematuria in Negroes, coincident with the blood sickling trait. J Urol 1950; 63:79-96.
- 12. Crone R, Jefferson SC, Pileggi VJ. Gross hematuria in sickle-cell trait. Arch Intern Med 1957: 100:597-603.
- 13. Knochel JP. Hematuria in sickle cell trait. The effect of intravenous administration of distilled water, urinary alkalinisation and diuresis. Arch intern Med 1969; 123:160-165.
- 14. Marynick SP, Ramsey EJ, Knochel JP. The effect of bicarbonate and distilled water on sickle cell trait hematuria and in vitro studies on the interaction of osmolality and pH on erythrocyte sickling cell trait. J Urol 1977; 118:793-796.
- 15. Savige JA, Brich DF, Fairley KF. Haematuria associated with ureaplasma infection in sickle cell trait. Aust NZ J Med 1982; 12:293-295.
- 16. Nagaharras D. clinexpnephrol. 2005.
- 17. Coulthaerd MG, Neloson A, Smith T, Perry JD. J clinpathol. Sep 2010; 63(9):823-39.

Sr. #	Author-s Full Name	Contribution to the paper	Author=s Signature
1	Irfana Hassan	Main Author of the research	Ley a
2	Abdul Baqi Durrani	Logistic support and help in writing	1.
3	Alishba Karim	Data collection, hand	مريد مار مريد مارا

AUTHORSHIP AND CONTRIBUTION DECLARATION

4