

DOI: 10.29309/TPMJ/2020.27.10.3962

PREVALENCE OF MALIGNANCY IN THYROID NODULE AT PEOPLE'S MEDICAL COLLEGE HOSPITAL (PMCH) NAWABSHAH.

Inayat Ali Zardari¹, Zulfiqar Ali Imtiaz Memon², Mashooque Ali Khowaja³, Naeem Ul Karim Bhatti⁴, Altaf Hussain Ghumro⁵, Imtiaz Ali Soomro⁵

ABSTRACT... Objectives: The purpose of study is to ascertain the prevalence of malignancy in thyroid single/multiple nodules after ascertaining the features of nodules on different criteria. Study Design: Cross Sectional Study. Setting: Department of Surgical at PMCH Nawabshah. Period: April 2015 to April 2018. Material & Methods: All patients got admission from OPD and they were investigated for the disease. All biochemical examinations were done. Thyroid profile with thyroid scan was obtained. Fine Needle Aspiration Cytology (FNAC) was done to diagnose the type of cells either benign/ malignant. The decision of the surgical procedure was done according to the FNAC report of the thyroid nodule. Results: Total 80 patients were investigated. 55 (68.75%) females, 35 (43.75%) male and 60 (75%) showed the benign cells and 20 (25%) patient's reports had malignant cells. Biopsies were sent for histopathology. 60 (75%) showed thyroid adenomas after biopsy. 10(12.5%) patients papillary carcinoma, 7 (8.75%) follicular, 2 (2.5%) medullary, 1 (1.25%) anaplastic, 0 for thyroid lymphoma, 0 thyroid carcinoma. 0 for squamous cell carcinoma, 40 (50%) were treated conservatively with thyroxine, 20 (25%) were operated for lobectomy. All malignant cases were undergone for total thyroidectomy. Conclusion: it is summed up that the prevalence of malignancy in thyroid nodules in our setup is only 25% that is the lower one as compared to other studies.

Key words: Adenoma, Biopsy, Malignancy, Prevalence, Thyroidectomy.

Article Citation: Zardari IA, Memon ZAI, Khowaja MA, Bhatti Naeem UI Karim, Ghumro AH, Soomro IA. Prevalence of malignancy in thyroid nodule at People's

Medical College Hospital (PMCH) Nawabshah. Professional Med J 2020; 27(10):2072-2075. **DOI:** 10.29309/TPMJ/2020.27.10.3962

MBBS, MS
 Assistant Professor Surgical Unit 3
 PUMHSW Nawabshah.

MBBS, MS
 Assistant Professor Surgical Unit 3 PUMHSW Nawabsha.

- 3. MBBS, FCPS
 Associate Professor Surgical Unit 3
 PUMHSW Nawabshah.
- MBBS, MS Senior Registrar Surgical Unit 2 PUMHSW Nawabshah.
- MBBS, M.S Senior Registrar Surgical Unit 3 PUMHSW Nawabshsh.
- MBBS, MS
 Senior Registrar Surgical Unit 2 PUMHSW Nawabshsh.

Correspondence Address: Dr. Altaf Hussain Ghumro

Department of Surgical Unit 3 PUMHS Nawabshah. altafkhadim@yahoo.com

Article received on: 20/07/2019
Accepted for publication: 25/01/2020

INTRODUCTION

Thyroid Nodules is simply defined as the discrete swelling within the thyroid gland. These commonly present as a single or multiple swellings in the thyroid gland. It could be solid or cystic. In adult's physical examination, the nodules are seen among the 5% to 7% whereas the autopsy has proved its incidence up to 50%. A wide variety of disorders are in thyroid nodules from benign to malignant with different clinical presentations. The incidence of dominant nodules is 23%. People with increasing age, females, deficiency of iron and having history of radiations. The patients of organ transplantation are vulnerable to develop the nodular thyroid.²

Recently its incidence has dramatically increased due to excessive use of radiological investigations like Ultrasound, CT scan, MRI and PET scan.³ Ionizing radiation is said to the common risk factor for thyroid nodules of different sizes. The nodules previously underwent for radiotherapy develop malignancy from 20% to 50%. Ultrasound shows prevalence of 20% to 76%. The other etiological factors includes smoking, obesity, increased use of alcohol, increase in ILGF-1, metabolic syndromes and fibroid uterus. Moreover, oral contraceptive therapy (OCT) and statins have decreased risk.⁴

They are of two types neoplastic and non-neoplastic. Neoplastic are subdivided into benign and malignant whereas non-neoplatic involves hyperplastic and inflammatory nodules. Colloid nodules commonly show characteristics of benign lesions with lowest risk of malignant lesion.⁵

Multi-nodular goiter represents monoclonal adenomas or colloid nodules. Colloid nodules show monoclonal cells doing replication in nodular pattern. It is difficult to different follicular neoplasm because of lack of vascular or capsular invasion. Thyroid is a radiosensitive organ so radiation causes somatic mutations rendering the organ to develop malignancy. It is common in children to develop the malignant transformation because of their higher proliferation in thyroid tissues.⁶

Initially, detailed history, physical examination, thyroid profile, thyroid scintigraphy, and thyroid ultrasound is necessary to make diagnosis. The measurement of thyroid stimulating hormone detects the poor or excessive function of the gland. The diagnosis incorporates FNAC, serum markers, genetic markers and various imaging methods like Ultrasound, MRI, CT, and PET scans. A high TSH level raises the risk of malignancy. Ultrasound can also the nodules of any size even the smallest nodules also. Incidental thyroid nodular malignancy rate is 24%.⁷

The rationale of our study is to ascertain the prevalence of malignancy in single/multiple nodular goiter after finding out the various biochemical and radiological etiological factors and taking preventing measures to prevent patients from posing them under radiological influence at early age.

MATERIAL & METHODS

All patients got admission from OPD of Surgical Faculty. History was taken thoroughly. History of radiation in past or childhood was taken. Family history of thyroid malignancy was also sought. Physical examination of the neck particularly front of neck was done to find out the nodule's number. All routine investigations were done. Thyroid profile was also done and thyroid scan also wherever it was considered to be necessary. Ultrasound of neck was also obtained to see the internal picture of thyroid itself and nodules also. Fine Needle Aspiration Cytology (FNAC) was done to know the type of cells either benign/ malignant. In case of follicular type of disease, FNAC did not decide the type of disease present. ENT opinion was also gotten to know the condition of tonsils apart from other parts of oral cavity. If the investigations showed hypothyroidism, patients were kept on oral therapy to furnish the deficient hormones of the body. In cases of Hyperthyroidism, patients were also treated conservatively. In case of benign or malignant cells found on investigations, the type of surgery was performed accordingly.

RESULTS

Total 80 patients were investigated. Of all, 55 (68.75%) females and 35 (43.75%) male were admitted to ensure their participation in the study.

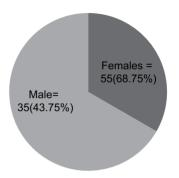

Figure-1

All patients were undergone for FNAC to know the type of cells present. On the basis of this, 60 (75%) showed the benign cells and 20 (25%) patient's reports had malignant cells. The patient's surgical procedure was decided accordingly. The patients with benign cells were operated for lobectomy, lobectomy with isthumectomy, and also total thyroidectomy keeping in view the number of nodules present in the gland. Of 60 patients with benign cells, 30(50%) patients were operated for lobectomy of the affected side, 10(20%) patients for lobectomy with isthumectomy and 20(40%) were undergone for total thyroidectomy.

S. No	Patients	Percent	Procedure			
1	30	50%	lobectomy			
2	7	11.6%	Subtotal thyroidectomy			
3	8	13.33%	Near total thyroidectomy			
3	15	25%	Total thyroidectomy			
Total	60					
Table-I.						

Biopsies were sent for histopathology. 60 (75%) showed thyroid adenomas after biopsy. Of 20

patients diagnosed neoplastic cells on FNAC, they were operated for total thyroidectomy and in some cases neck dissection. Their biopsies were sent for histopathology and the results were obtained after a period of 10-15 days. 10(12.5%) patients papillary carcinoma, 7 (8.75%) follicular, 2(2.5%) medullary, 1(1.25%) anaplastic, 0 for thyroid lymphoma, 0 thyroid carcinoma. 0 for squamous cell carcinoma.

S. No	Patients	Percentage	Biopsy Report			
1	10	12.5%	Papillary carcinoma			
2	7	8.75%	Follicular carcinoma			
3	2	2.5%	Medullary carcinoma			
4	1	1.25%	Anaplastic carcinoma			
5	0	0	Lymphoma			
Total	20					
Table-II.						

DISCUSSION

Anterior neck masses could be congenital or acquired. Carcinomas of tongue, tonsil and thyroid malignancy are also anterior neck masses. Thyroid nodules also present as anterior neck swellings/masses which could be benign, cystic and malignant. Age is co morbid factor in these conditions. The common inflammatory neck masses are enlarged lymph nodes either superficial or deep ones. The carcinomas of aero digestive tract also present with neck masses.⁸

Majority of thyroid nodules are benign. Malignancy is suspected when there is higher TSH level, history of radiation exposure in past and some ultrasound findings suspecting malignancy. Solitary nodules have higher degree of developing malignancy than multi nodular goiter.⁹

Thyroid nodules are more common among women than men. These occur usually in iodine deficient areas. A study of two decades showed the incidence of 0.8% in men and 5.3% in women. In our study, the incidence is seen common in females which are near 69%. Another analysis of 1985 patients showed that ultrasound cannot diagnose the benign or malignant nodules accurately. Same is found in our Sonographic

findings. In this same study, aspiration in multinodular goiter missed the diagnosis of malignancy. In our study, the diagnosis of malignancy was made on FNAC.¹⁰

There are multiple options utilized in some studies for evaluation of thyroid nodules. Some are of the opinion that there is no need of FNAC unless ultrasound shows any suspicious pathology in the gland. Other opinion is that in every patient, FNAC is of pivotal importance to diagnose the disease. Second thought is also supported by American Association of Clinical Endocrinologist. In our study, FNAC is done in every patient to differentiate benign from malignant. Recent recommendations are that the FNAC should only be done in suspicious cases of Malignancy on noninvasive radiological investigation. In several studies, the use of Doppler ultrasound was done. But in our study, no any such attempt was made.¹¹

In study, results were made on the basis of biopsies of every nodule. Same was also adopted in our study that all nodules were excised and sent for histopathology to diagnose the disease.¹²

The prognosis of this disease depends upon the histopathology and the type of tumor detected apart from other factors like age, size of tumor and presence of distant metastasis. The prognosis of papillary carcinoma is good whereas anaplastic has poor prognosis. There are multiple factors involved in recurrence of the disease. These include male, mediastinal lymph nodes, delayed presentation and multicentricity of intrathyroidal tumor.¹³

CONCLUSION

In the end, it is concluded that the prevalence of malignancy in solitary/multiple thyroid nodules in our study is only 25% that is the lower one as compared to other studies.

Copyright© 25 Jan, 2020.

REFRENCES

 Pemayun TG. Current diagnosis and management of thyroid nodules. Acta Med Indones. 2016 Jul; 48(3):247-257.

- Haugen BR, Alexander EK, Bible KC, Doherty GM, Mandel SJ, Nikiforov YE, Pacini F, Randolph GW, Sawka AM, Schlumberger M, Schuff KG, Sherman SI, Sosa JA, Steward DL, Tuttle RM, Wartofsky L. 2015 American thyroid association management guidelines for adult patients with thyroid nodules and differentiated thyroid cancer: The American Thyroid Association Guidelines Task Force on Thyroid Nodules and Differentiated Thyroid Cancer. Thyroid. 2016 Jan; 26(1):1-133.
- Popoveniuc G, Jonklaas J. Thyroid nodules. Med. Clin. North Am. 2012 Mar; 96(2):329-49.
- 4. Nikiforov YE, Seethala RR, Tallini G, Baloch ZW, Basolo F, Thompson LD, Barletta JA, Wenig BM, Al Ghuzlan A, Kakudo K, Giordano TJ, Alves VA, Khanafshar E, Asa SL, El-Naggar AK, Gooding WE, Hodak SP, Lloyd RV, Maytal G, Mete O, Nikiforova MN, Nosé V, Papotti M, Poller DN, Sadow PM, Tischler AS, Tuttle RM, Wall KB, LiVolsi VA, Randolph GW, Ghossein RA. Nomenclature revision for encapsulated follicular variant of papillary thyroid carcinoma: A paradigm shift to reduce overtreatment of indolent tumors. JAMA Oncol. 2016 Aug 01; 2(8):1023-9.
- Walfish PG, Strawbridge HT, Rosen IB. Management implications from routine needle biopsy of hyperfunctioning thyroid nodules. Surgery. 1985 Dec; 98(6):1179-88.
- La Vecchia C, Malvezzi M, Bosetti C, Garavello W, Bertuccio P, Levi F, et al. Thyroid cancer mortality and incidence: A global overview. Int J Cancer. 2015; 136:2187–95.

- 7. Brito JP, Gionfriddo MR, Al Nofal A, Boehmer KR, Leppin AL, Reading C, et al. The accuracy of thyroid nodule ultrasound to predict thyroid cancer: Systematic review and meta-analysis. J Clin Endocrinol Metab. 2014; 99:1253–63.
- 8. Burman KD, Wartofsky L. **Thyroid nodules—NEJM.** Nejm. 2015; 373:2347–56.
- Russ G, Bonnema SJ, Erdogan MF, Durante C, Ngu R, Leenhardt L. European Thyroid Association guidelines for ultrasound malignancy risk stratification of thyroid nodules in adults: the EU-TIRADS. European Thyroid Journal. 2017;6(5):225-37.
- 10. Gharib H, Papini E, Garber JR, Duick DS, Harrell RM, Hegedüs L, Paschke R, Valcavi R, Vitti P. American association of clinical endocrinologists, american college of endocrinology, and associazione medici endocrinologi medical guidelines for clinical practice for the diagnosis and management of thyroid nodules–2016 updateappendix. Endocrine practice. 2016 May 1;22(Supplement 1):1-60.
- Gharib H, Papini E. Thyroid nodules: clinical importance, assessment, and treatment. Endocrinol Metabol Clin N Am. 2007; 36(3):707-35.
- Ogilvie JB, Piatigorsky EJ, Clark OH. Current status of fine needle aspiration for thyroid nodules. Adv Surg. 2006; 40:223-38.
- Mohammed Hillu Surriah, Amine Mohammed Bakkour, Riad Rahman Jallod Al-Asadi, Laith Qauis Majeed. Evaluation of solitary thyroid nodule by clinical presentation, fine needle aspiration cytology and thyroid scan. International Surgery Journal Surriah MH et al. Int Surg J. 2019 May; 6(5):1429-1435.

AUTHORSHIP AND CONTRIBUTION DECLARATION							
Sr. #	Author(s) Full Name	Contribution to the paper	Author(s) Signature				
1	Inayat Ali Zardari	Conception and design.	a soul				
2	Zulfiqar Ali Imtiaz Memon	Critical revision of the article for important intellectual content.	Brown Ale				
3	Mashooque Ali Khowaja	Data collection.	25 to 2				
4	Naeem UI Karim Bhatti	Drafting of the article.	4.1				
5	Altaf Hussain Ghumro	Statistical expertise.					
6	Imtiaz Ali Soomro	Proforma filling.	(DATE:				