ORAL SUBMUCOUS FIBROSIS; ROLE OF LYCOPENE IN THE MANAGEMENT

Muhammad Zeeshan¹, Ayesha Shakeel², Hafiz Yasir Mahmood³, Muhammad Zeeshan⁴

ABSTRACT... Objectives: In this study we investigate the effectiveness of lycopene in the management of oral submucous fibrosis (OSF) when intralesional steroids also given in combination. Study Design: Cross sectional study. Setting: Dental Section Allied Hospital, Faisalabad. Period: Eight months from September 2016 to April 2017. Methodology: This cross sectional study was initiated after approval from hospital ethical board. Collected Information was entered in SPSS computer software version 23 and analyzed for possible results. Mean and SD was calculated and presented for quantitative data like age, VAS score and mouth opening. Frequency (percentages) were calculated and presented for qualitative data such as gender. Post stratification statistical chi square test was used to see effect modification. P value \leq 0.05 was considered as significant. **Results:** Overall, there were 100% (n=354) patients. Total patients who were selected for the study had the habit of chewing areca nut either in natural form or in the form of Pan Masala, gutkha or mawa. Gutkha is the most common form of areca nut used, i.e. 65.8% (n=233) patients were using it. In our study average increase in mouth opening from baseline (before treatment) was 5.12±1.03 mm in group A. 4.20±1.26 mm in group B and 3.40±0.19 mm in group C at six week. Conclusion: When Lycopene used combined with intralesional steroids and Hyaluronidase its effectiveness is better in improving the mouth opening its symptoms in patients with Oral Submucous Fibrosis (OSF). It was also found that there was no side effects.

Key words: Lycopene, OSF, Mouth Opening, Burning Sensation.

Article Citation: Zeeshan M, Shakeel A, Mahmood HY, Zeeshan M. Oral submucous fibrosis; role of lycopene in the management. Professional Med J 2018; 25(4):520-525. DOI:10.29309/TPMJ/18.4314

1. BDS Ex. House Officer Dental Section Allied Hospital, Faisalabad.

2. BDS Ex. House Officer Dental section Allied Hospital, Faisalabad.

- BDS Ex. House Officer Dental section Allied Hospital, Faisalabad.
- 4. M Phil Statistician Nishtar Medical University, Multan.

Correspondence Address: Dr. Muhammad Zeeshan Address: Room No. 417 Qasim Hall Nishtar Medical University, Multan. ziali143@hotmail.com

Article received on: 15/09/2017 Accepted for publication: 15/12/2017 Received after proof reading: 05/04/2018

INTRODUCTION

Oral sebaceous fibrosis (OSF) is a malignant disease of oral cavity sometime chronic in nature and may affect pharynx.1 From last few years it is a conflict of interest and under debate issue due to its chronic resistant nature. In Asia OSF was predominantly found in Indian population.² In many studies various factors were reported such as; hypersensitivity, deficiency of vitamin B12, capsaicin, autoimmunity, chronic iron deficiency and betel nut alkaloids, most common of which is chewing areca.3 Chewing areca increase the formation of collagen that stimulates production of free radicals in body which may lead to fibrosis. Increase production of free radicals also responsible for high oxidation of fatty acids and affects contents of cell membrane which may results tumor formation.⁴ Areca chewing is a common mouth freshener used in Indian

community and have deep roots in their history. In Pakistan exact data and studies not available which shows incidence of OSF due to areca nut chewing? All previous studies were conducted on limited populations most of them conducted in Karachi where areca was famous with name of "Chaliyya". In a study it was reported that in Karachi 40.8% school going population is using areca. Excessive use of areca chewing and⁵ its contents ulcerate the cell structures like, nucleic acid, lipids, proteins and cell membrane.6 Its use also denatured the vitamins, creates malnutrition and damages the mucosa of oral cavity.^{7,8} When dentists concern about its treatment modalities antioxidants are the best choices which stabilize free radicals in early phase of cell involvement. A most effective antioxidant is lycopene, synthesized by the plants and microorganisms. Lycopene is stronger antioxidant than alpha

tocopherol (lycopene is ten times stronger) and beta carotenes (lycopene is twice more stronger).^{9,10} Among available antioxidants no one have ability.

METHODOLOGY

This cross sectional study was done in Dental Section Allied Hospital, Faisalabad in duration of six months from September 2016 to February 2017. This cross sectional study was initiated after approval from hospital ethical board; informed written consent was obtained from patients or their attendants and ensured about confidentiality/ privacy. Sample size of study was calculated with WHO approved sample size calculator by using following characteristics: Confidence Interval 95%, Power of study 80% proportion of accuracy use (p) 64.4% by using non probability consecutive sampling technique. Patients with history of chewing arecanut and its products, burning on ingestion of fast food, limited mouth opening without use of band (palpable and non palpable) were included in the study. Patients of malignant OSF diagnosed histologically were excluded from the study.

complete prophylaxis After and detailed information about severity and malignancy condition patients were counseled to stop chewing arecanut. Total number of patients were grouped as group A, B and C by lottery method (Patients will be asked to pick up a folded paper containing name of groups, and the patient will be placed in that group according to the folded paper chosen by him). Patients in group A were treated with Lycopene capsule (16mg), single capsule daily and dexamethasone 1.5 mg and "Hyaluronidase 1500 IU mixed with lignocaine injection" two times in a week. Group B were given oral multivitamins daily plus intralesional dexamethasone injection 1.5 mg two times in a week and Hyaluronidase 1500 IU mixed with lignocaine. In group C patients were given only weekly intralesional injections of Dexamethasone 1.5 ml & Hyaluronidase 1500 IU with lignocaine two times in a week without any other supplement. All patients were followed up upto six weeks and evaluated at every week for; Habits, mouth opening and burning sensation. All parameters

were recorded before start of treatment and considered as baseline and then on every week for comparison of betterment. Burning sensation was measured by measuring VAS score. Size of mouth opening was recorded by measurement of interincisal distance from the mesioincisal edge of the maxillary right central incisor to the mesioincisal edge of the mandibular right central incisor by using a measuring instrument (vernier calipers). If any tooth was missing other side was used for measurement of distance or mouth opening.

Collected Information was entered in SPSS computer software version 23.1 and analyzed for possible results. Mean and SD was calculated and presented for quantitative data like age, VAS score and mouth opening. Frequency (percentages) were calculated and presented for qualitative data such as gender. Post stratification statistical chi square test was used to see effect modification. P value \leq 0.05 was considered as significant.

RESULTS

Overall, there were 100% (n=354) patients. About 65.8% patients have habit of chewing gutka. Duration of habits was 5.06 ± 2.01 years. (Range: 1 to 12 years).

The study population was subdivided into three groups; 33.33% (n=118) in each of the three groups. The mean age and VAS score of the patients, in group A, was 32.27 ± 6.15 years and 6.85 ± 1.77 respectively. There were 99.2% (n=117) males and 0.8% (n=1) female, in group A. In group B age and VAS score was 30.92 ± 6.68 years and 7.03 ± 1.86 respectively. There were 93.2% (n=110) males and 6.8% (n=8) females in group B. In group C age and VAS score was 32.66 ± 6.42 years and 7.28 ± 1.62 respectively. There were 98.3% (n=116) males and 1.7% (n=2) females, in group C. (Table-I).

Group A

Mouth opening from baseline measurement (before treatment) was 2.01 ± 1.03 mm at week six. After complete treatment the mean distance of mouth opening from 1 week to sixth week was

 2.28 ± 0.95 mm, 3.25 ± 1.16 mm, 3.68 ± 1.51 mm, 4.48 ± 1.23 mm, 4.89 ± 1.0 mm and 5.08 ± 1.05 mm respectively in group number A. When mean mouth opening values of six weeks (1-6 weeks) were compared with the baseline values, it was found that p-values 0.000, 0.000, 0.000, 0.000, 0.000 and 0.000 respectively, these values are statistically significant. (Table-II)

Group B

When mouth opening was compared with before treatment values to week 6 was 2.46 ± 1.26 mm. when posttreatment values were compared mouth opening, from 1 to 6 weeks, was 2.55 ± 0.83 mm, 2.85 ± 1.14 mm, 3.47 ± 0.55 mm, 3.84 ± 0.73 mm, 4.47 ± 0.84 mm and 4.5 ± 0.61 mm respectively, in group B. On comparison of mouth opening from 1-6 weeks with before treatment values, it was found that the means are statistically significant; p-values 0.000, 0.000, 0.000, 0.025, 0.000 and

0.020 respectively. (Table-III)

Group C

When mouth opening was compared with before treatment values to week 6 was 2.19 ± 0.19 mm. After treatment the mean mouth opening, from 1 to 6 weeks, was 1.57 ± 1.48 mm, 1.98 ± 0.53 mm, 2.6 ± 0.56 mm, 3.23 ± 0.80 mm, 3.5 ± 0.96 mm and 4.6 ± 0.94 mm respectively, in group C. On comparison of average mouth opening from week 1-6 with before treatment values, it was found p-values 0.000, 0.000, 0.036, 0.013, 0.000 and 0.000 respectively; statistically significant. (Table-IV)

On comparison of average mouth opening among all the three groups (A, B and C), there was significant difference between the groups (p=0.000). (Table-V)

Variable	Group A	Group B	Group C	Test of Sig.
Gender	M=99.2%, F=0.8%	M=93.2%, F=6.8%	M=98.3%, F=1.7%	$\chi^2 = 8.096$ p=0.018
Age	32.27±6.15 years	30.92±6.68 years	32.66±6.42 years	t=1.611 p=0.108
VAS Score	6.85±1.77	7.03±1.86	7.28±1.62	t=-0.749 p=0.454
Table-I. Demographic variables				

Duration	Change Mouth Opening (mm)	Test of Sig.
Week 1	2.28±0.95	t=3.764 p=0.000
Week 2	3.25±1.16	t=4.98 p=0.000
Week 3	3.68±1.51	t=-4.254 p=0.000
Week 4	4.48±1.23	t=-7.206 p=0.000
Week 5	4.89±1.0	t=-8.089 p=0.000
Week 6	5.08±1.05	t=-15.656 p=0.000
Table-II. Mouth opening changes during treatment inA group		

Duration	Change Mouth Opening (mm)	Test of Sig.	
Week 1	2.55±0.83	t=13.584 p=0.000	
Week 2	2.85±1.14	t=8.509 p=0.000	
Week 3	3.47±0.55	t=5.496 p=0.000	
Week 4	3.84±0.73	t=2.306 p=0.025	
Week 5	4.47±0.84	t=3.56 p=0.000	
Week 6	4.5±0.61mm	t=-2.404 p=0.020	
Table-III. Mouth opening changes during treatment in			

Table-III. Mouth opening changes during treatment inB group

Professional Med J 2018;25(4):520-525.

Duration	Chan	ige Mouth Opening (mm) Te	st of Sig.	
Week 1		2.78±1.48		=12.835 =0.000	
Week 2		3.10±0.53		t=7.525 p=0.000	
Week 3		3.15±0.56	-	=2.146 =0.036	
Week 4		3.23±0.80	3.23±0.80 t=-2.588 p=0.013		
Week 5		3.5±0.96		t=-4.185 p=0.000	
Week 6		4.6±0.94		=-10.801 ==0.000	
	Table-IV. Mouth open	ing changes during trea	tment in C group		
Time Points Compared	Group	Mean±S.D	F-Value	P-value	
	А	5.12±1.03			
Week o to Week 6	В	4.20±1.26	341.11	0.000	
	С	3.40±0.19			

Table-V. Comparison of mouth opening between groups at six weeks and baseline

DISCUSSION

Lycopene is main carotenoid mostly found in tomatoes, having potent anticancer activity in variety of cancer.¹¹ Antioxidant activity of lycopene have role in treatment of many chronic diseases and in early symptoms. In many oral diseases like OSF, leukoplakia and malignant lesions lycopene play an important role for the management plan.¹²

Nidhi Elizabeth et al¹³ conducted a study on comparison of lycopene and multivitamins and concluded that when Lycopene was administered combined with intralesional steroids and Hyaluronidase drugs it was found that lycopene is too much effective in treatment of mouth opening and its symptoms when used in patients with Oral Submucous Fibrosis OSF.

Kaur H et al¹⁴ also conducted a study on this topic and concluded that Lycopene and intralesional steroids and Hyaluronidase is significantly effective in treatment of OSF by improving the mouth opening and reducing the symptoms of OSF there were no side effects were reported with its use.

Selvam NP et al¹⁵ conducted a study on lycopene and its effectiveness in OSF and concluded that Lycopene in combination with intralesional steroids and Hyaluronidase is more effective than any other drug in combination or alone which are used in treatment of OSF.

Dipti Singh et al¹⁶ conducted a study on use of lycopene and intralesional injection of steroids and concluded that Lycopene is better than intralesional betamethasone injectable in improvement of mouth opening and reduction of burning sensation.

Katharia et al¹⁷ reported in his study that in the treatment plan of OSMF, with intralesional placental extracts the burning sensation improved by 40.2% and Anshumalee N et al¹⁸ reported 54-60% reduction in burning sensation with IFN on comparison of both groups it was observed mean burning sensation in Group I was high and significant as compared to Group II. P was < 0.001.

Lycopene have an important role in inhibition of hepatic fibrosis in rats and in human fibroblast activity in vitro conditions. So, it can be used in the management of OSMF Kitade et al.¹⁹

Kopuri RK et al²⁰ conducted a study on efficacy of lycopene and concluded that Lycopene have better results when compared to curcumin in the management of OSMF, but when studies conducted on larger sample size and prolong follow-ups are necessary for better understanding the role of curcumin in the management of OSMF and its symptoms.

CONCLUSION

When Lycopene used combined with intralesional steroids and Hyaluronidase its effectiveness is better in improving the mouth opening its symptoms in patients with Oral Submucous Fibrosis (OSF). It was also found that there was no side effects.

Copyright© 15 Dec, 2017.

REFERENCES

- Shamila H, Andrabi S, Imtiyaz A. Sociodemographic factors associated with sputum positivity rates for Tuberculosis in patients with cough in Srinagar hospital, India. Pacific Journal of Medical Sciences. 2012; 9(2).
- Chole RH, Gondivkar SM, Gadbail AR, Balsaraf S, Chaudhary S, Dhore SV, et al. Review of drug treatment of oral submucous fibrosis. Oral oncology. 2012; 48(5):393-8.
- Gupta M, Mishra P, Shrivastava K, Singh N, Singh P. Oral submucous fibrosis-current concepts of aetiology & its management. Journal Of Applied Dental and Medical Sciences. 2015;1(1).
- Mohammad H, Hadi NI, Younus S, Ahmed F, Younus N. Potentially significant biomarkers in oral submucous fibrosis. Pakistan Journal of Medicine and Dentistry. 2015;4(02):51.
- Ganie SA, Dar TA, Bhat AH, Dar KB, Anees S, Zargar MA, et al. Melatonin: a potential anti-oxidant therapeutic agent for mitochondrial dysfunctions and related disorders. Rejuvenation research. 2016; 19(1):21-40.
- Asif M, Khodadadi E. Medicinal uses and chemistry of flavonoid contents of some common edible tropical plants. Journal of paramedical sciences. 2013; 4(3).
- G Mouritsen O. Gastrophysics of the oral cavity. Current pharmaceutical design. 2016; 22(15):2195-203.
- Caffrey PB, Frenkel GD, Mcandrew KL, Marks K. A Model of the Development of cisplatin resistance in human small cell lung cancer xenografts. In Vivo. 2016; 30(6):745-9.
- 9. Aslani BA, Ghobadi S. Studies on oxidants and

antioxidants with a brief glance at their relevance to the immune system. Life sciences. 2016; 146:163-73.

- Burton-Freeman BM, Sesso HD. Whole food versus supplement: comparing the clinical evidence of tomato intake and lycopene supplementation on cardiovascular risk factors. Advances in Nutrition: An International Review Journal. 2014; 5(5):457-85.
- Singh M, Bagewadi A. Comparison of effectiveness of calendula officinalis extract gel with lycopene gel for treatment of tobacco-induced homogeneous leukoplakia: A randomized clinical trial. International Journal of Pharmaceutical Investigation. 2017; 7(2):88.
- Nayak A, Anitha B, Bhattacharya A, Podder S. Efficacy of lycopene in combination with Vitamin E in management of oral submucous fibrosis-A clinical prospective study. Journal of Advanced Medical and Dental Sciences Research. 2015; 3(3):21.
- Elizabeth N, Gurumani S, Tukalan G. A comparative study between management of oral submucous fibrosis. Journal of Evolution of Medical and Dental Sciences. 2014; 3(47):11344-9.
- 14. Kaur H, Singh A, Goyal S. Use of lycopene in the management of oral submucous fibrosis: a clinical study. 2016.
- 15. Selvam NP, Dayanand AA. Lycopene in the management of oral submucous fibrosis. Asian J Pharm Clin Res. 2013; 6(3):58-61.
- Singh D, Shashikanth MC, Misra N, Agrawal S. Lycopene and intralesional betamethasone injections in the management of oral submucous fibrosis. Journal of Indian Academy of Oral Medicine and Radiology. 2014; 26(3):264.
- 17. Katharia SK, Singh SP, Kulshreshtha VK. **The effects of** placental extract in management of oral-submucous fibrosis. Indian J Pharm. 1992; 24(3):181-3.
- Anshumalee N, Shashikanth MC, Shambulingappa P, Deepak U. Lycopene: A promising antioxidant. J Indian Acad Oral Med Radiol 2007; 19(4):458-63.
- Kitade Y, Watanabe S, Masaki T, Nishioka M, Nishino H. Inhibition of liver fibrosis in LEC rats by a carotenoid, lycopene, or a herbal medicine, Sho-saiko-to. Hepatol Res. 2002; 22(3):196-205.
- Kopuri RK. A comparative study of the clinical efficacy of lycopene and curcumin in the treatment of oral submucous fibrosis using ultrasonography. J Int Oral Health. 2016; 8(6):687-91.

5

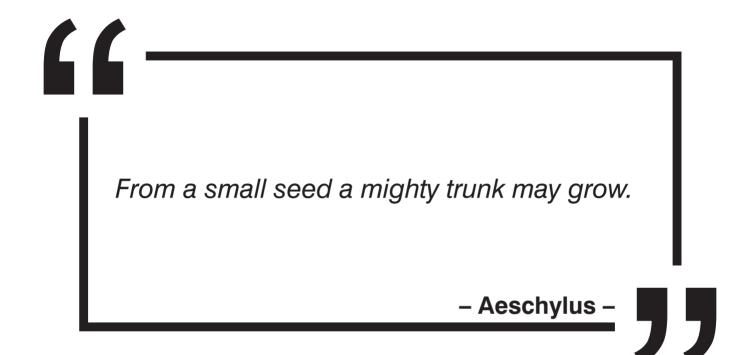

AUTHORSHIP AND CONTRIBUTION DECLARATION

Sr. #	Author-s Full Name	Contribution to the paper	Author=s Signature
1	Muhammad Zeeshan	Conceive idea, Design study	Mitter
2	Ayesha Shakeel	Manuscript Writing	Auto
3	Hafiz Yasir Mahmood	Data collection	Aper
4	Muhammad Zeeshan	Data Analysis, Proof Reading	Lastert.

6